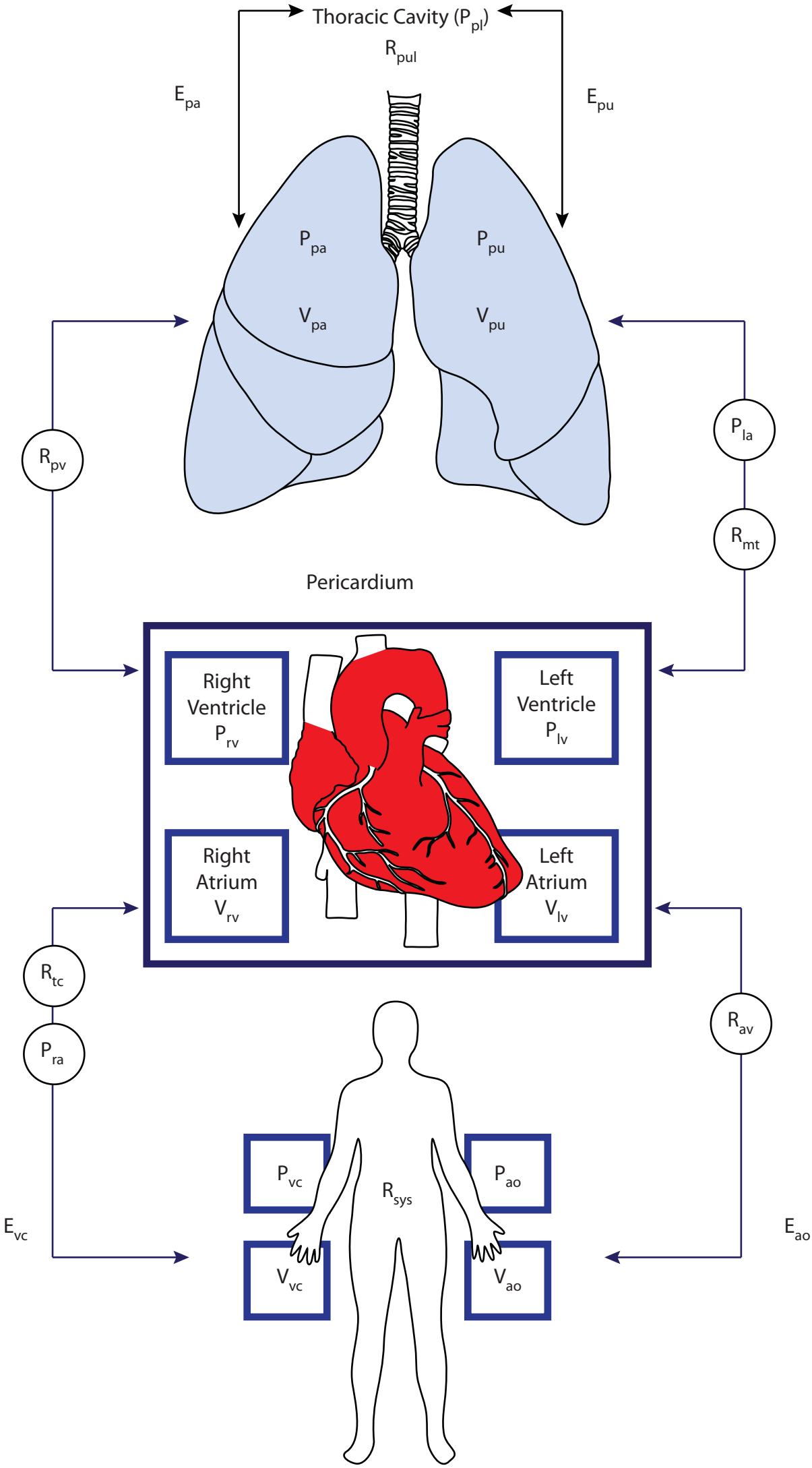

Thoracic Cavity (P_{pl})
R_{pul}
E_{pa}
E_{pu}
P_{pa}
V_{pa}
P_{pu}
V_{pu}
R_{pv}
P_{la}
R_{mt}
Pericardium
Right Ventricle P_{rv}
Left Ventricle P_{lv}
Right Atrium V_{rv}
Left Atrium V_{lv}
R_{tc}
P_{ra}
R_{av}
P_{vc}
R_{sys}
P_{ao}
E_{vc}
E_{ao}
V_{vc}
V_{ao}